# Posterior view of the liver



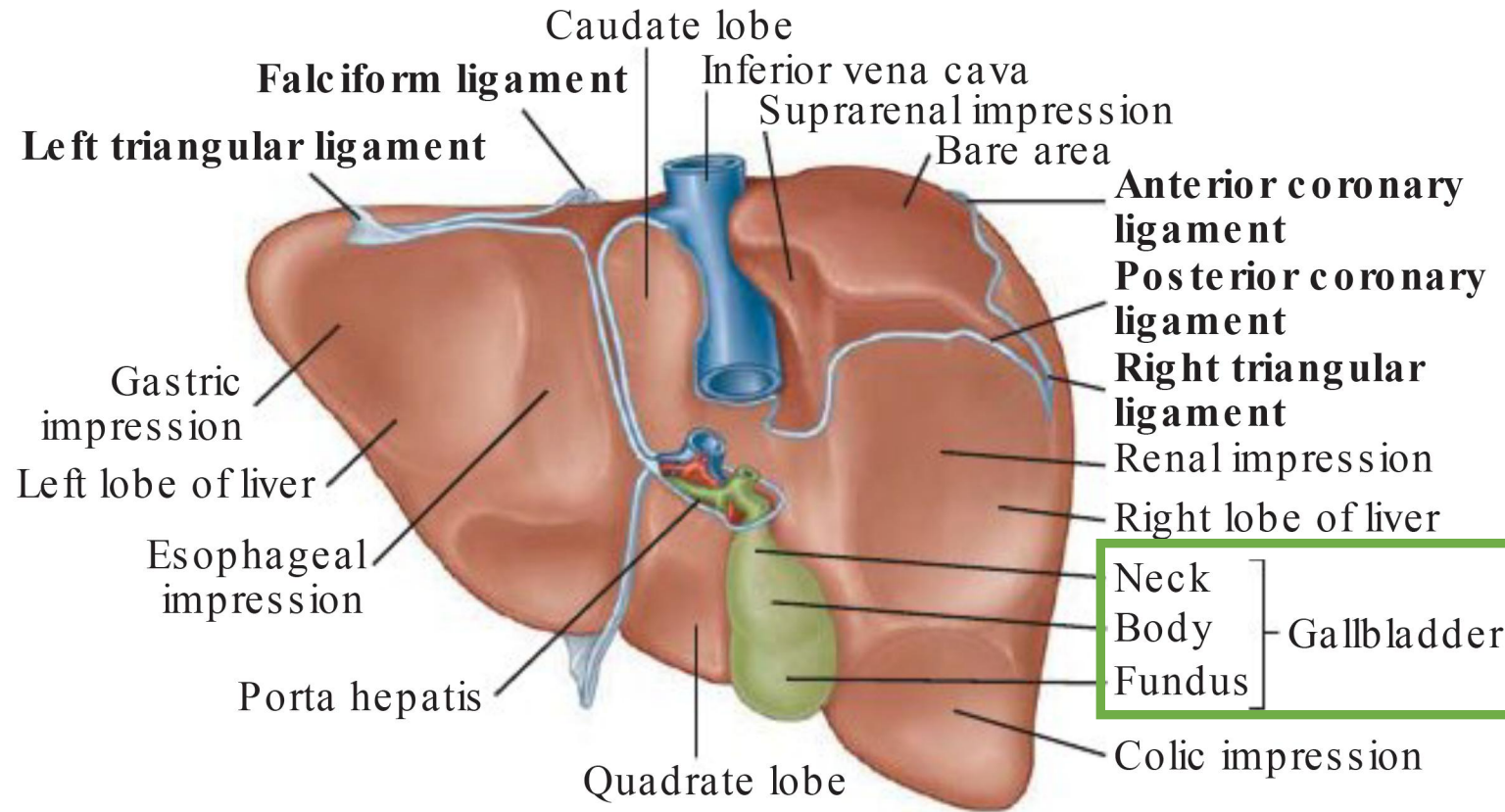

Source: Gray's Basic Anatomy

# Duct system for bile





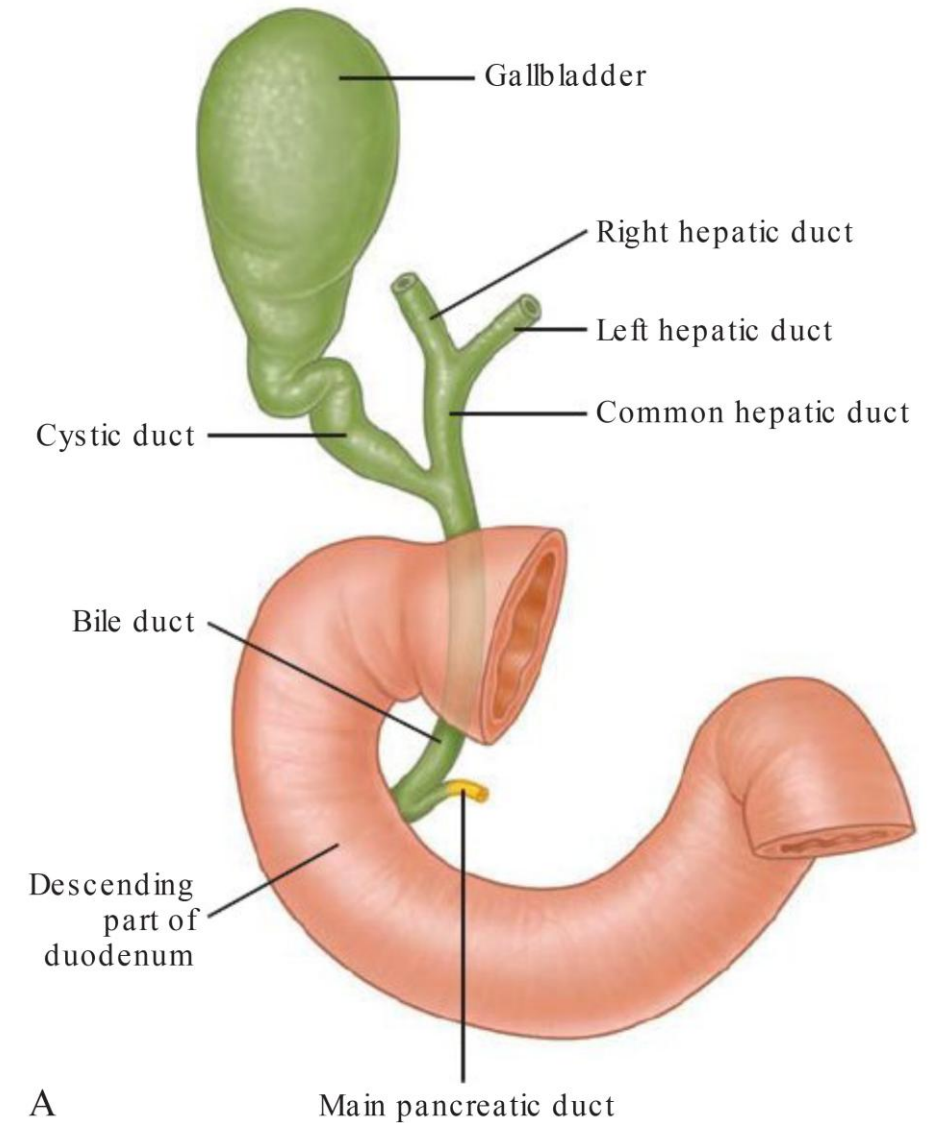

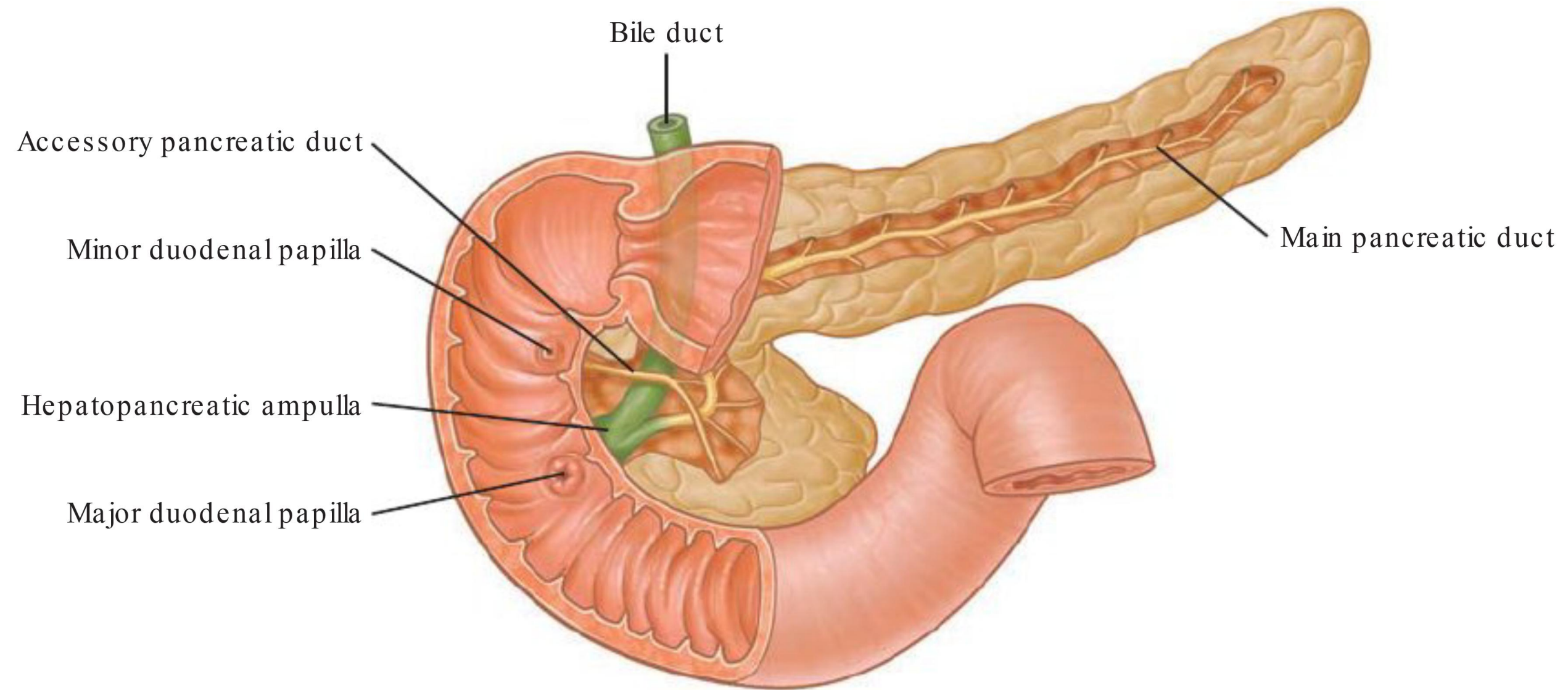

# Arterial supply to the gallbladder

